Lesion interpretation

How blocked is blocked?



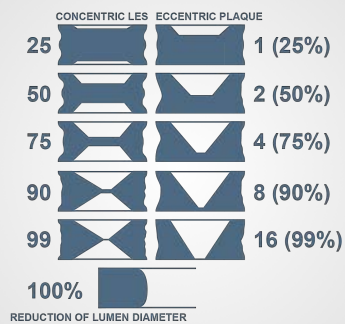

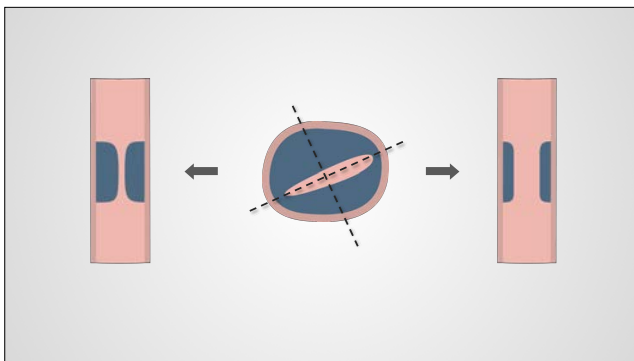

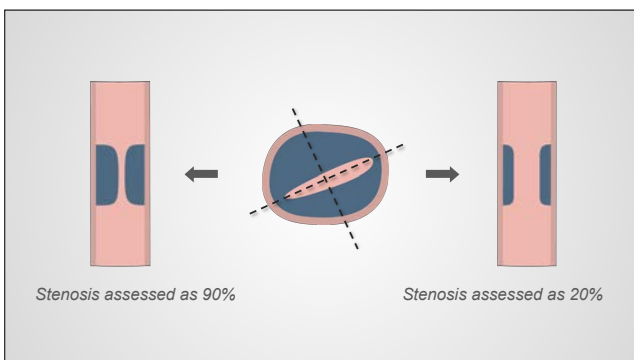

Left anterior oblique (LAO) 40°, cranial 25°



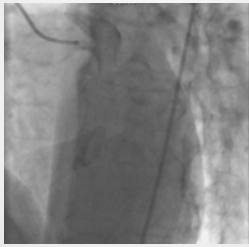

Left lateral (LLAT) 90°



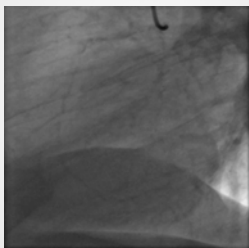

Right anterior oblique (RAO) 30°, cranial 25°



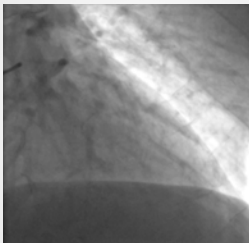

Right anterior oblique (RAO) 30°, cranial 25°



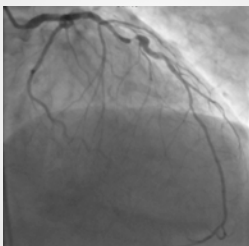

Left anterior oblique (LAO) 40°, caudal 35°



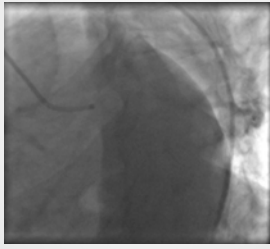

Summary



Summary



Summary

